PAEDIATRICS UPPER ABDOMINAL ULTRASOUND

Name:

Sonographer:

Relevant clinical history:



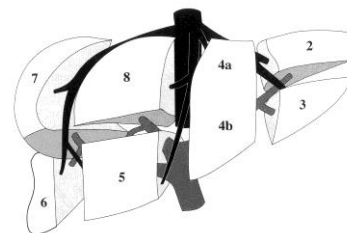

Region

NAD

Comments:

Liver

☐

Size: Normal / Abnormal Texture: Normal / Coarse

Surface: Smooth / Nodular Para-umbilical vein patent: Yes / No

Pancreas

☐

Visualisation: Head ☐ Neck ☐ Body ☐ Tail ☐

Gallbladder

☐

Calculi: Yes / No Tender: Yes / No

Wall Thickness:mm (Normal $\leq 3\text{mm}^1$)



Common Duct

☐

.....mm (Normal $\leq 6\text{mm}^1$ Post cholecystectomy $\leq 10\text{mm}$)

Rt Kidney

☐

.....cm

Lt Kidney

☐

.....cm



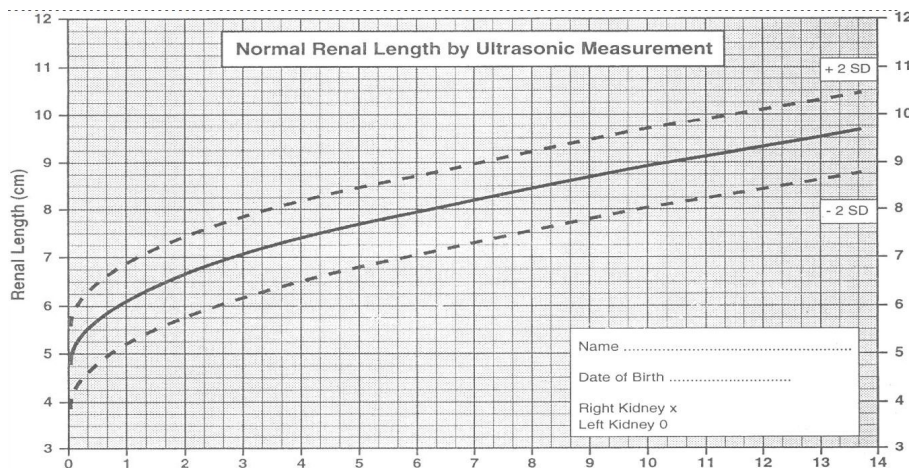

Spleen

☐

.....cm (Normal $\leq 12\text{cm}^6$)

Aorta

☐

.....cm A-P (Normal $\leq 2.4\text{cm}$ if patient $\leq 60\text{years}^3$)

IVC

☐

Ascites

Yes / No

Comments: